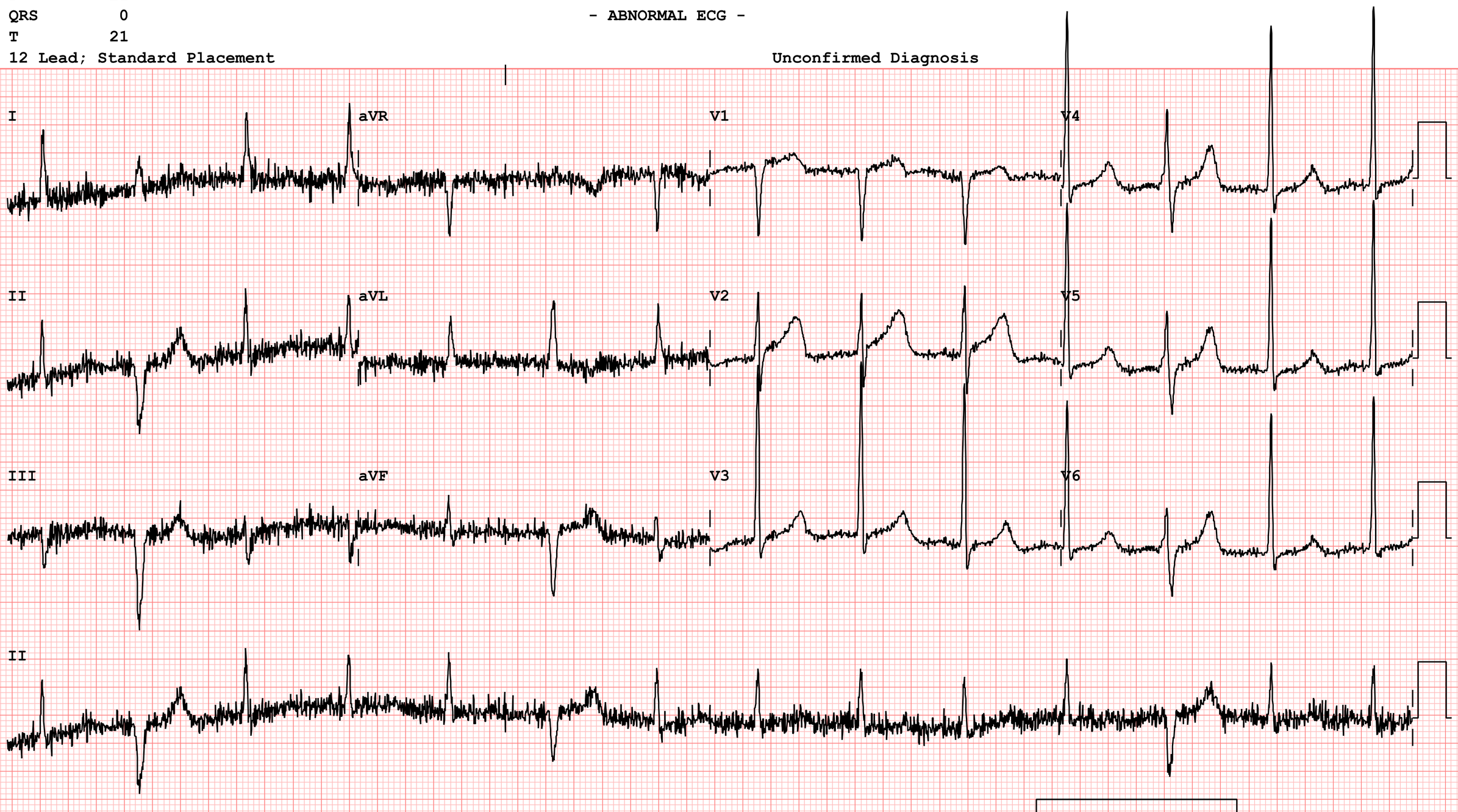
THANGALLAPELLY KISHAN 30/07/2021 11:33:46

65 Years Male SRINIVASA HEART CENTRE,HNK,WGL.

Rate	82	. SINUS RHYTHM.....normal P axis, V-rate 50- 99
RR	732	. INCOMPLETE LEFT BUNDLE BRANCH BLOCK.....QRSd>110mS, terminal axis(-90,-1)
PR	152	. PROLONGED QT INTERVAL.....QTc >500mS
QRSD	114	. ARTIFACT IN LEAD(S) I,II,III,aVR,aVL,aVF,V1,V2,V3,V4,V5,V6 AND BASELINE WANDER IN
QT	459	LEAD(S) V2,V6
QTcB	536	
QTcF	509	
--AXIS--		
P	21	
QRS	0	
T	21	

- ABNORMAL ECG -

12 Lead; Standard Placement Unconfirmed Diagnosis



Device: Speed: 25 mm/sec Limb: 10 mm/mV Chest: 10.0 mm/mV F 60~ 0.15-150 Hz 100B CL P?